





Belarusian State Medical University, Pediatric surgical centre, Republican scientific and practical centre "Mother and Child"

Our experience in thoracoscopic treatment of congenital diaphragmatic hernia in newborns

Aliaksandr Svirsky, Vasiliy Averin, Aliaksandr Mahlin, Aksana Svirskaya, Egor Alesin Gdansk 18-20.2014

Background and aims.

The treatment of newborns with congenital diaphragmatic hernia (CDH) is still actual problem. Changing management tactics had led to an improvement in results last decade. The mini-invasive surgical procedure was developed and introduced in clinic adding new

The goal is to determine the effectiveness of thoracoscopy in treatment of CDH in newborns.

Methods and Materials.

The retrospective analysis of treatment of 127 infants with CDH during the period from 1993 to 2013 in Pediatric Surgery Center of Minsk, Belarus was conducted. From 1993 to 2006, the newborns were operated on 1-2 admission day. Traditional methods laparotomy and thoracotomy applied in 59 of 65 children in this group, 16 patients died. Two patients were operated after 1 month age and excluded from investigation. Postoperative lethality was 27.1%, the overall mortality rate - 30.7%. Postoperative complications have demanded 18 (30.5%) reoperations in 13 patients, including 4 hernias relapse.

From January 2007 operation are produced only in children with stable condition on the 6-8 day of life. The use of HFOV by VIASYS is method of stabilization of the newborn, in addition to other therapeutic activities.

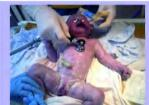

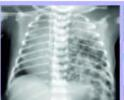

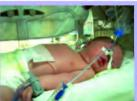



Fig.1-4 Assessment and stabilization the clinical condition of newborn with CDH

The main hernia repair operative method from December 2009 is thoracoscopic plastic of diaphragm.

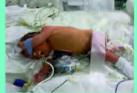

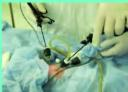

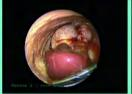

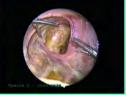

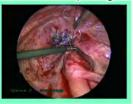

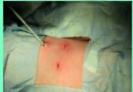



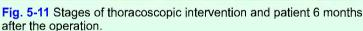

The 62 children have been treated. Operations were performed in 54 children: 16 children by traditional methods and 38 completed mini-invasive intervention. Four patients were operated after 1 month age and excluded from investigation.

Results.

Four patients (7.4%) died postoperatively and overall mortality amounted to 12.9%. Reoperations took place in 10 patients (18.6%), 5 children have recurrent hernia after thoracoscopic plastic. Four of them returned to clinic in a few months after discharge. One child relapse marked twice in 6 months. All children repeatedly operated with thoracoscopy, in four cases patches were applied.

No complications were revealed in early postoperative period in patients with hernia relapse repair.

Tab.1 The results of treatment in different groups

Sign	Comparison group (n=65)	The core group (n=62)
	n (%)	n (%)
Excluded patients	2 (3.07%)	4 (6.4%)
Operation treatment	59	54(16∜38⁺)
Preoperative lethality	4 (6.1%)	4 (6.4%)
Postoperative lethality	12 (27.1%)	4 (7.4%)
Overall mortality rate	16 (30.7%)	8 (12.9%)
Postoperative complications	18 (30.5%)	10 (18.6%)
(including hernia relapse)	4 (6.7%)	5 (9.2%)

traditional operations

** thoracoscopic plastic of diaphragm

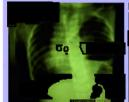

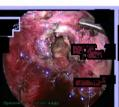

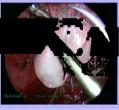

Fig 12-14 The hernia relapse and thoracoscopic plastic of diaphragm with patch

Conclusion:

Thoracoscopic repair for CDH is feasible and safe. Minimal trauma, good cosmetic results, and rapid recovery are all important advantages of this method. However, the further long term results investigation are necessary for an objective assessment of the application of thoracoscopy in treatment of congenital diaphragmatic hernia in newborns.

- ferences:
 Bagolan P, Casaccia G, Crescenzi F, et al. Impact of a current treatment protocol on outcome of high-risk congenital diaphragmatic hernia. J Pediatr Surg 2004;39:313 8.
 Bysiek A, Zajac A, Budzynska J, et al. Evolution of diaphragmatic hernia management in the years 1991-2002.
 Bury Pediatr Surg 2005;15:17-21.
 Taskin M, Zengin K, Unal E, et al. Laparoscopic repair of congenital diaphragmatic hernias. Surg Endosc 2002;16(5):869.
 Shah AV, Shah AA. Laparoscopic approach to surgical management of congenital diaphragmatic hernia in the newborn.
 J Pediatr Surg 2002;37:548 50.
 Becmeur F, Jamali RR, Moog R, et al. Thoracoscopic treatment for delayed presentation of congenital diaphragmatic hernia in the infant. Surg Endosc 2001;15:1163 6.
 Arca MJ, Barnhat PC, Ledli JL, et al. Early experience with minimally invasive repair of congenital diaphragmatic hernia: results and lessons learned. J Pediatr Surg 2003;38:1563-8.