



Belarusian State Medical University



Organ-preserving spleen surgery in children.

Vasiliy Averin, Aliaksandr Svirsky, Aliaksandr Mahlin, Nikolai Averin

Belarusian State Medical University, the Pediatric surgical Centre, Minsk, Republic of Belarus.

Gdansk 18-20.2014

non-parasitic cysts and benign tumors in spleen were disposed

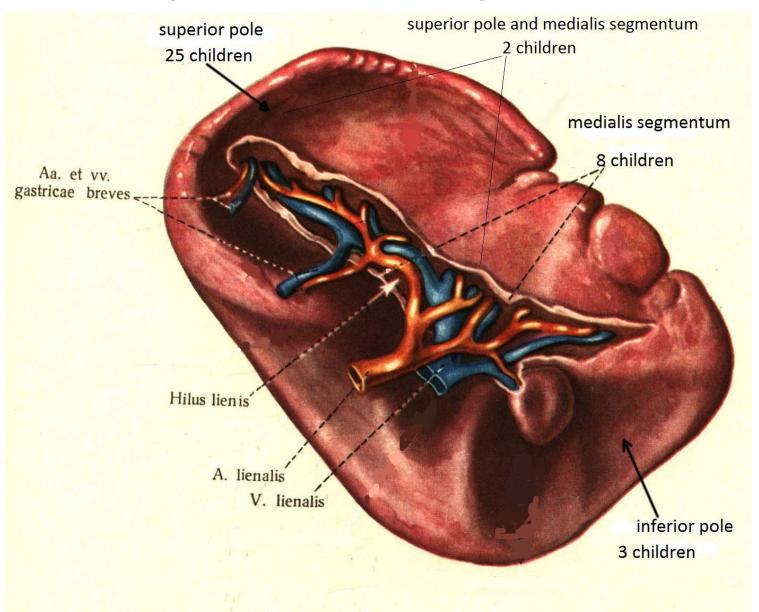

35 children with non-parasitic cysts and 3 patients with lymphangiomas of spleen have been treated in the Center of Pediatric Surgery from 2001 till 2013

- The age of 22 girls and 16 boys was from 7 till 17 years (average 11,8).
- True cysts were revealed in 15 cases, false cysts - in 20, and 3 patient had a lymphangioma.

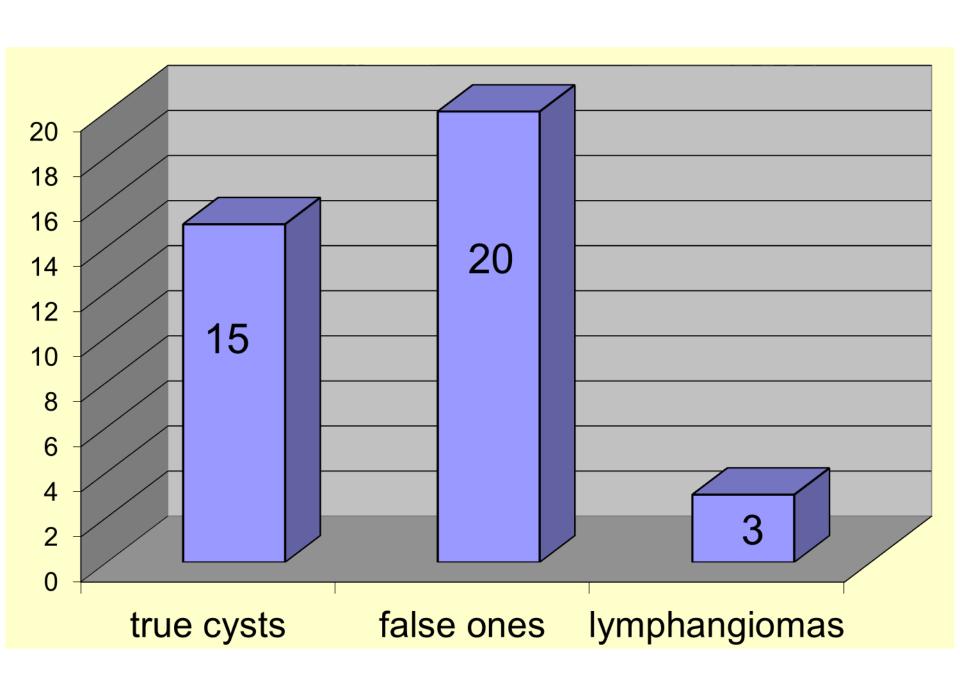

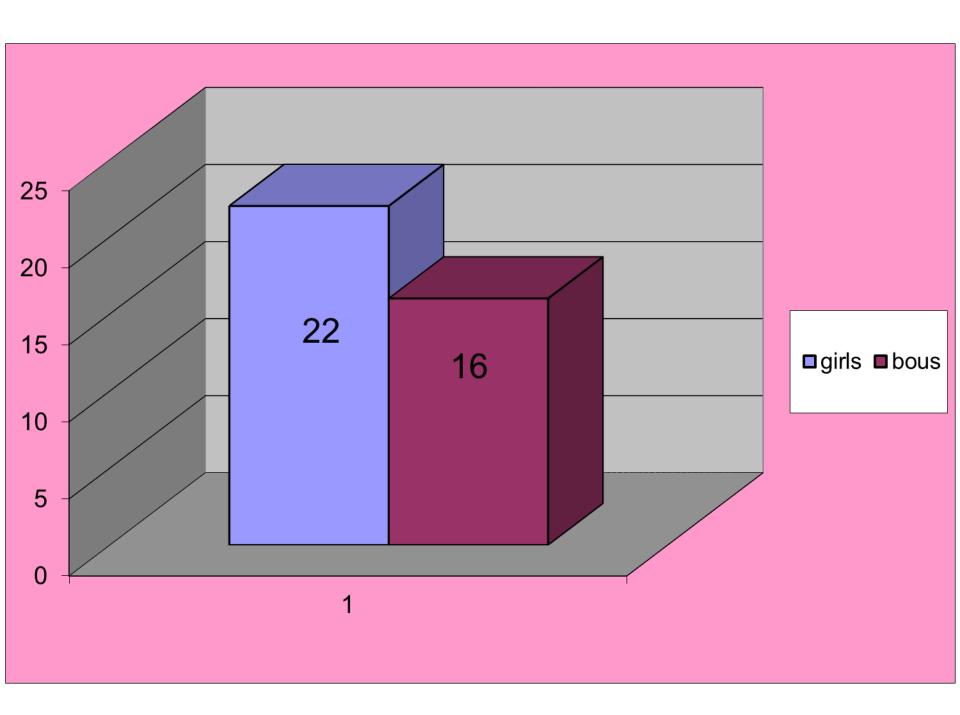

abdominal asymmetry

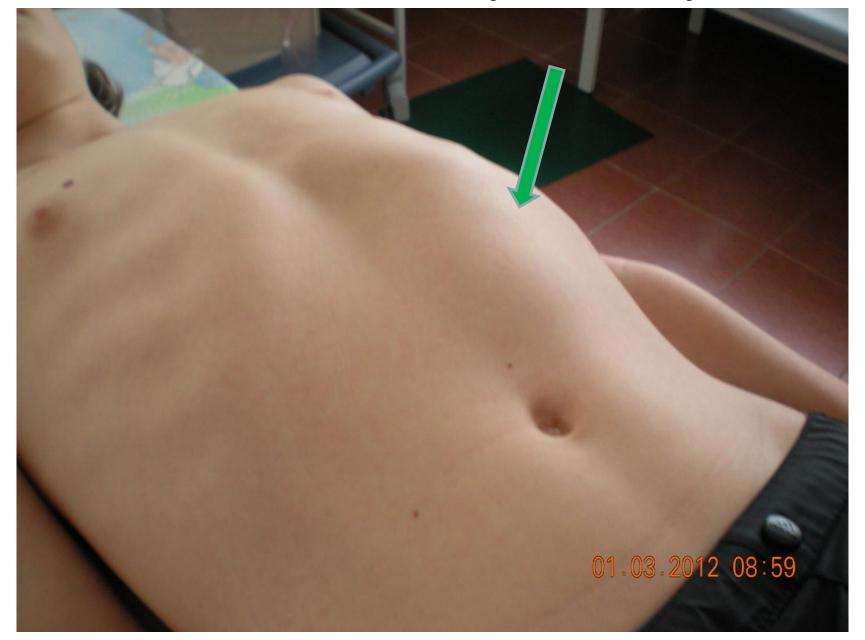

Diagnostic US lien's cysts

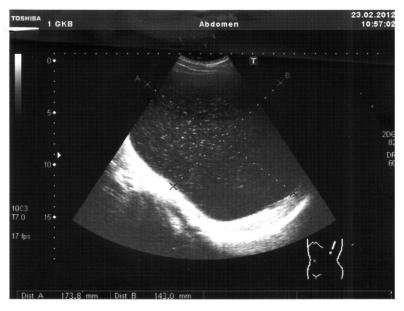

rantel

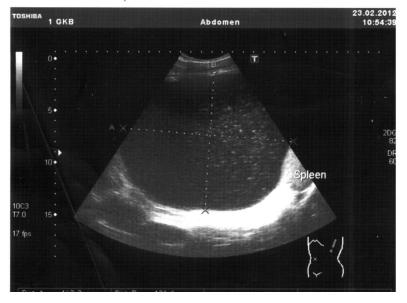

All children had been operated

- 29 laparoscopies:
- cyst enucleation 1
- resection of the cysts walls till the spleen tissue bodes – 16
- spleen pole resection with the cyst 12
- 9 laparotomies:
- cyst enucleation 2
- spleen pole resection with the cyst 5
- upper and middle segmentsresection with cyst - 2

non-parasitic cyst during obliquelaparotomy approach

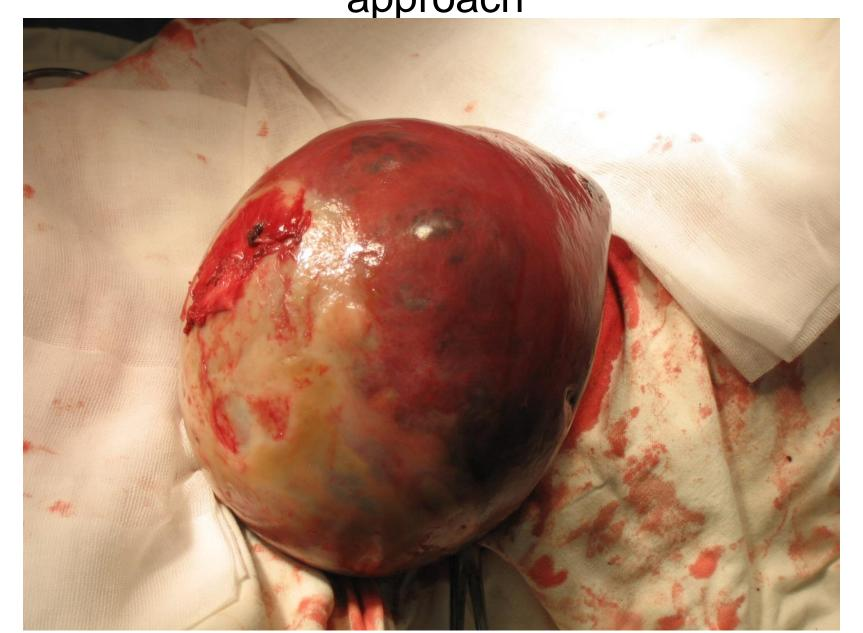

spleen pole resection with cyst



Diagnostic US lien 3 weeks later after operation

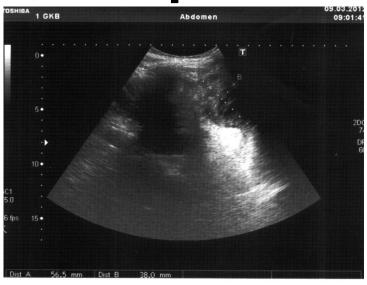

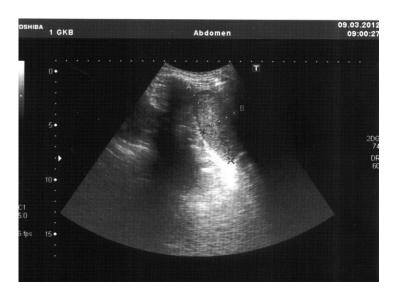

Conclusion:

- Spleen cysts are usually asymptomatic and represents themselves sporadic US-study (81,5% - in our clinic)
- Now making the diagnosis of spleen cysts is quite simple
- Organ preserving operations in patients with in spleen cyst treatment are operations of choice
- Laparoscopy surgery in such cases is preferable